Echocardiographic Atlas of Adult Congenital Heart Disease

Hakimeh Sadeghian, Zahra Savand-Roomi
DOC | *audiobook | ebooks | Download PDF | ePub



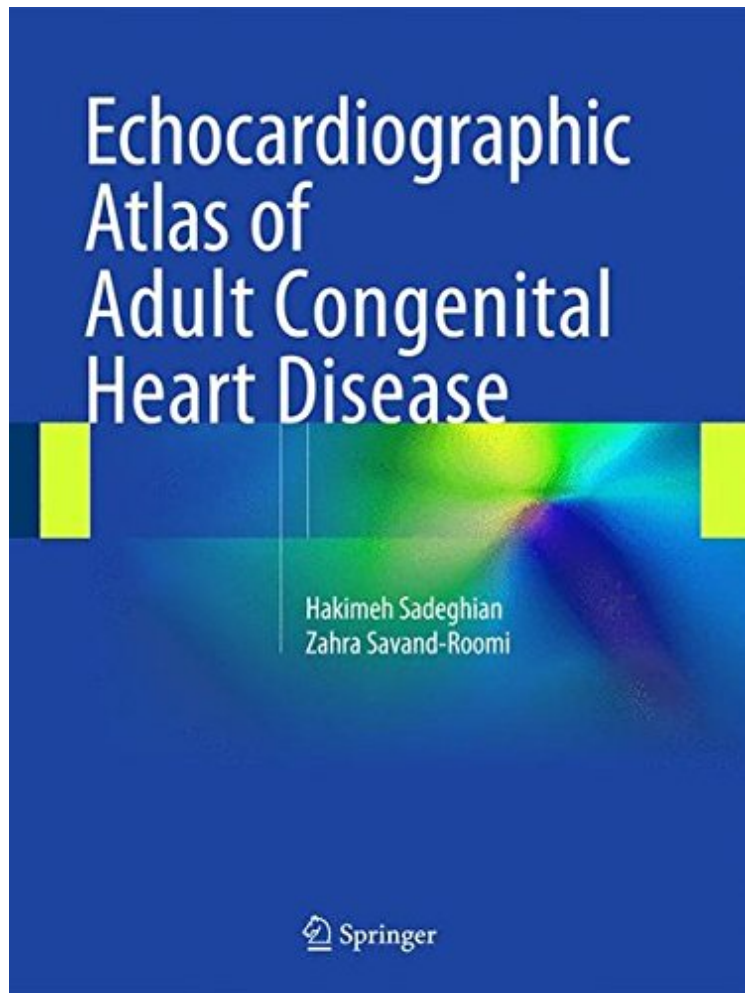

#4230390 in Books 2015-08-11 Original language: English PDF # 1 11.22 x 1.06 x 8.561, .0 #File Name: 3319129333517 pages | File size: 28.Mb

Hakimeh Sadeghian, Zahra Savand-Roomi : Echocardiographic Atlas of Adult Congenital Heart Disease
before purchasing it in order to gauge whether or not it would be worth my time, and all praised Echocardiographic Atlas of Adult Congenital Heart Disease:

0 of 1 people found the following review helpful. Five Stars By AAA Very meticulous work in select the different types and variants of cardiac anomalies. Congratulations.. AAA

This atlas of echocardiography presents more than 100 cases of adult congenital heart disease, from diagnosis to treatment follow-up. The coverage is broad, encompassing atrial and ventricular septal defects, patent ductus arteriosus, cyanotic adult congenital heart disease, and numerous other anomalies, as well as findings on fetal echocardiography. For each disease, all echocardiographic images and views which proved of diagnostic value are

arranged sequentially, with inclusion of transesophageal echocardiographic images whenever appropriate. Additional pertinent information is provided relating to diagnosis and treatment, and key teaching points are highlighted. The superb quality of the illustrations and the range of cases considered (including many rare ones) ensure that this atlas will be of great value for cardiology residents and fellows and highly relevant to day-to-day practice.

From the Back Cover This atlas of echocardiography presents more than 100 cases of adult congenital heart disease, from diagnosis to treatment follow-up. The coverage is broad, encompassing atrial and ventricular septal defects, patent ductus arteriosus, cyanotic adult congenital heart disease, and numerous other anomalies, as well as findings on fetal echocardiography. For each disease, all echocardiographic images and views which proved of diagnostic value are arranged sequentially, with inclusion of transesophageal echocardiographic images whenever appropriate. Additional pertinent information is provided relating to diagnosis and treatment, and key teaching points are highlighted. The superb quality of the illustrations and the range of cases considered (including many rare ones) ensure that this atlas will be of great value for cardiology residents and fellows and highly relevant to day-to-day practice.